

Non-occluding Bypass Thrombosis Showing Increasing Diagnostic Accuracy of Coronary Computer Tomography

Jules Miazza¹, David Winkel², Friedrich Eckstein¹ and Denis Berdajs^{1*}

¹Department of Cardiac Surgery, University Hospital Basel, Basel, Switzerland

²Department of Radiology, University Hospital Basel, Basel, Switzerland

*Corresponding author: Prof. Dr. Denis Berdajs, Department of Cardiac Surgery University Hospital Basel, Spitalstrasse 21, 4031 Basel, Switzerland. E-mail: denis.berdajs@usb.ch

Received: August 27, 2022; Accepted: September 15, 2022; Published: October 05, 2022

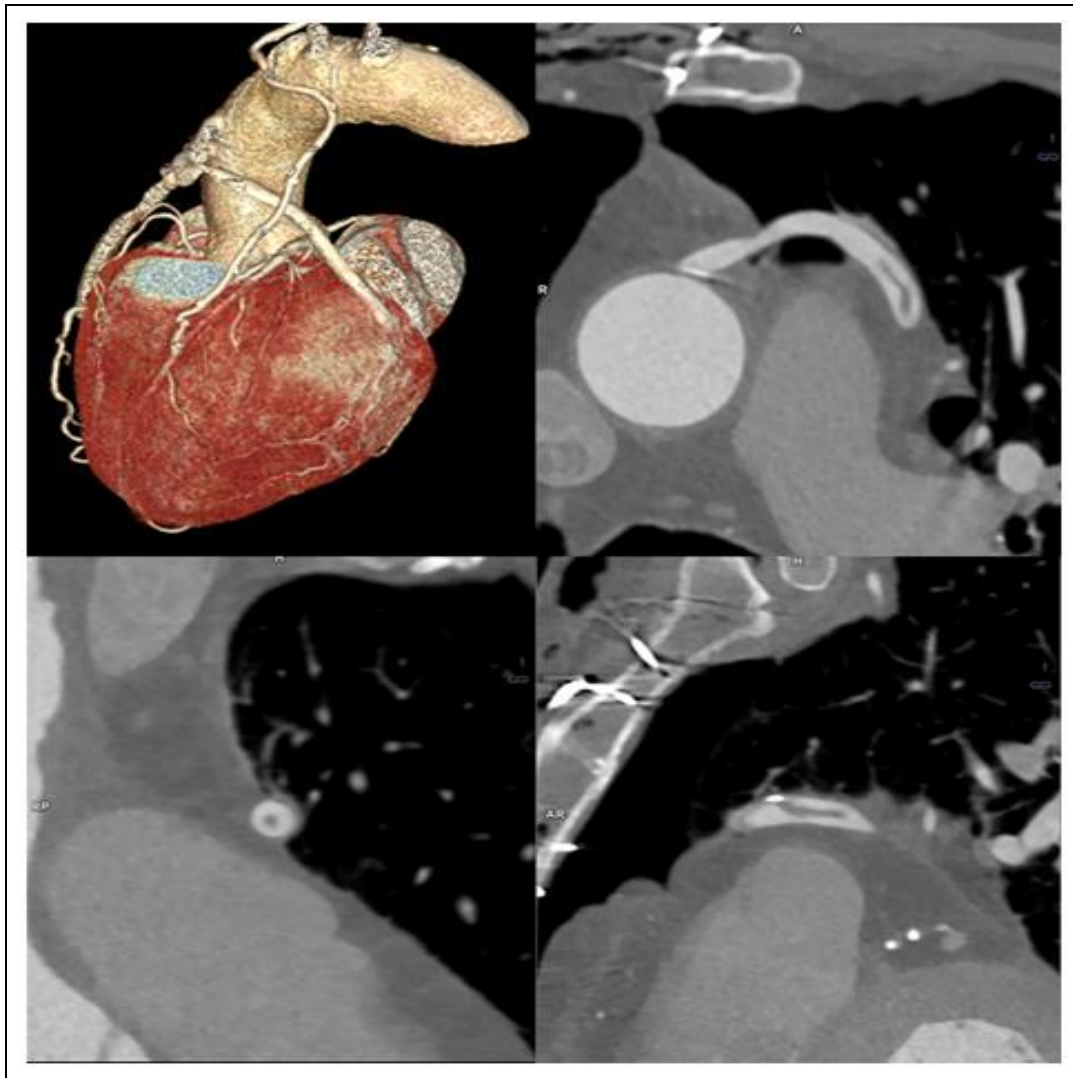

Figure 1: A case of aortocoronary bypass thrombosis on postoperative day 6 in a 72-year old male patient with hereditary thrombophilia. This image illustrates the increasing usefulness of coronary computer tomography in cardiovascular imaging for postoperative patency control.